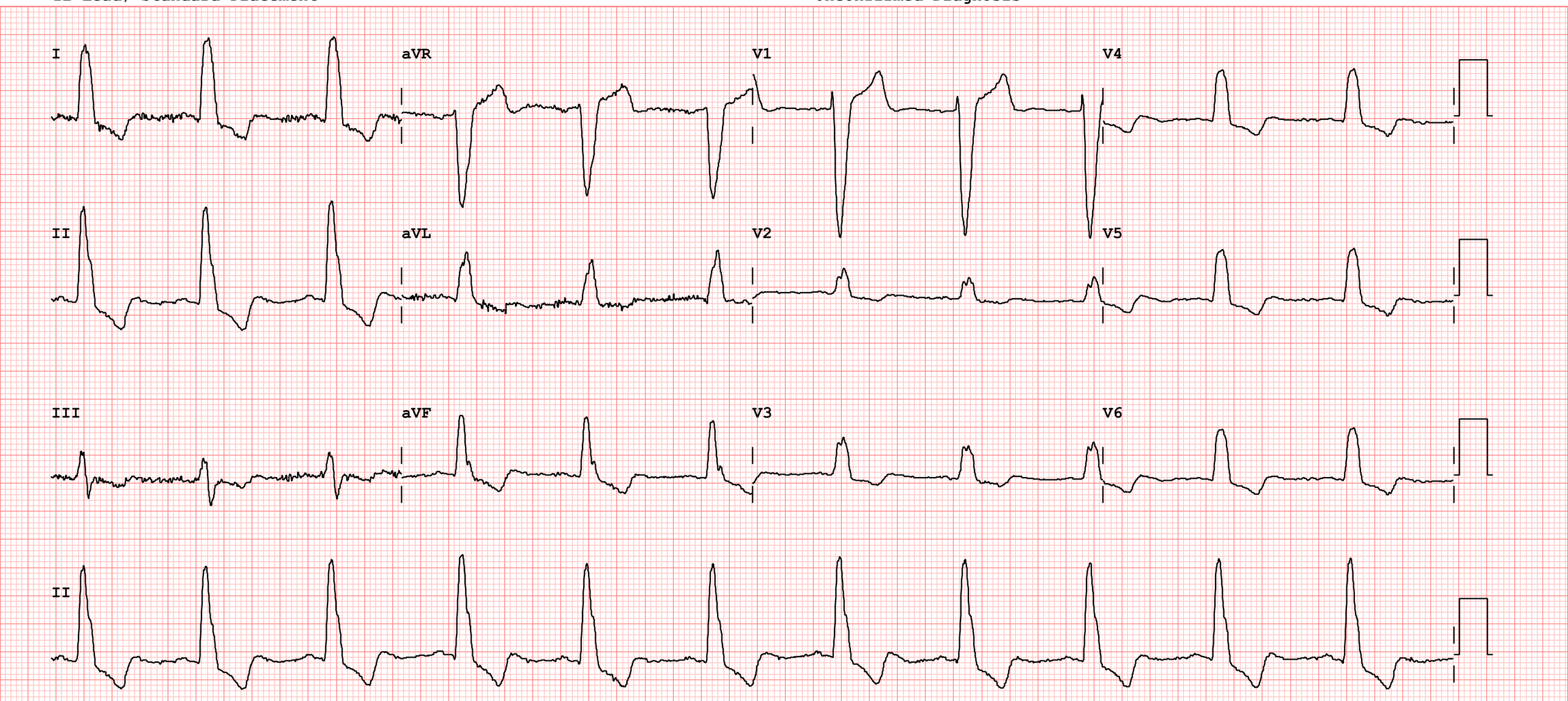
RAVIKISHORE MOPARTHI 16/09/2024 18:25:42

49 Years Male SRINIVASA HEART CENTRE,HNK,WGL.

Rate	66	. SINUS RHYTHM	normal P axis, V-rate 50- 99
RR	909	. LEFT BUNDLE BRANCH BLOCK	QRSd>120, broad/notched R
PR	148		
QRSD	163		
QT	425		
QTcB	446		
QTcF	439		
--AXIS--			
P	42		
QRS	31		
T	225		

- ABNORMAL ECG -

12 Lead; Standard Placement Unconfirmed Diagnosis



Device: Speed: 25 mm/sec Limb: 10 mm/mV Chest: 10.0 mm/mV F 60~ 0.15-150 Hz 100B CL P?